A preliminary map of the naso (supraclavicular fossa) reflex areas.



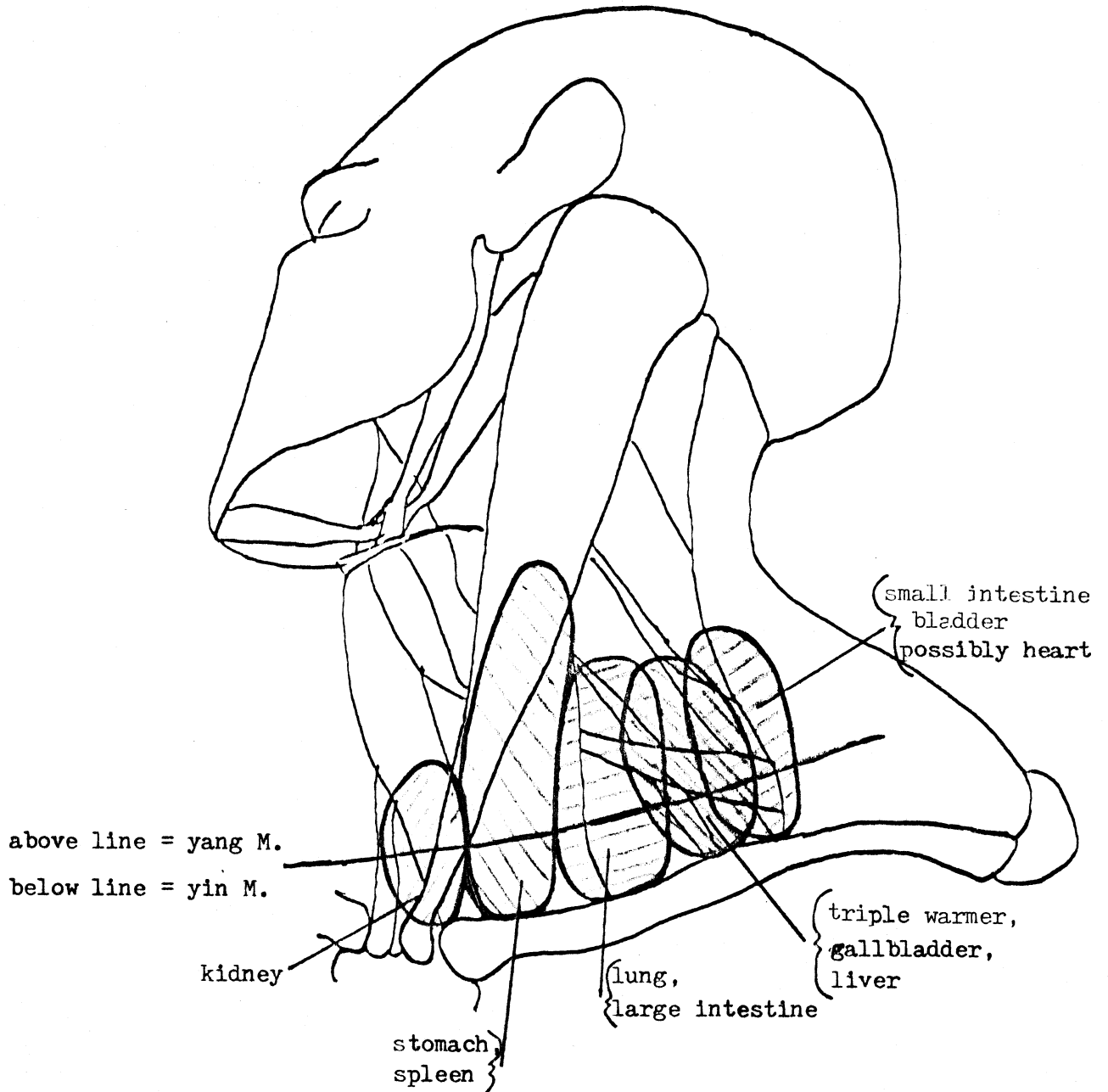

meridian reflex area



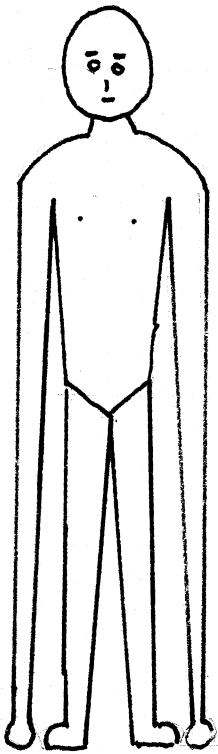

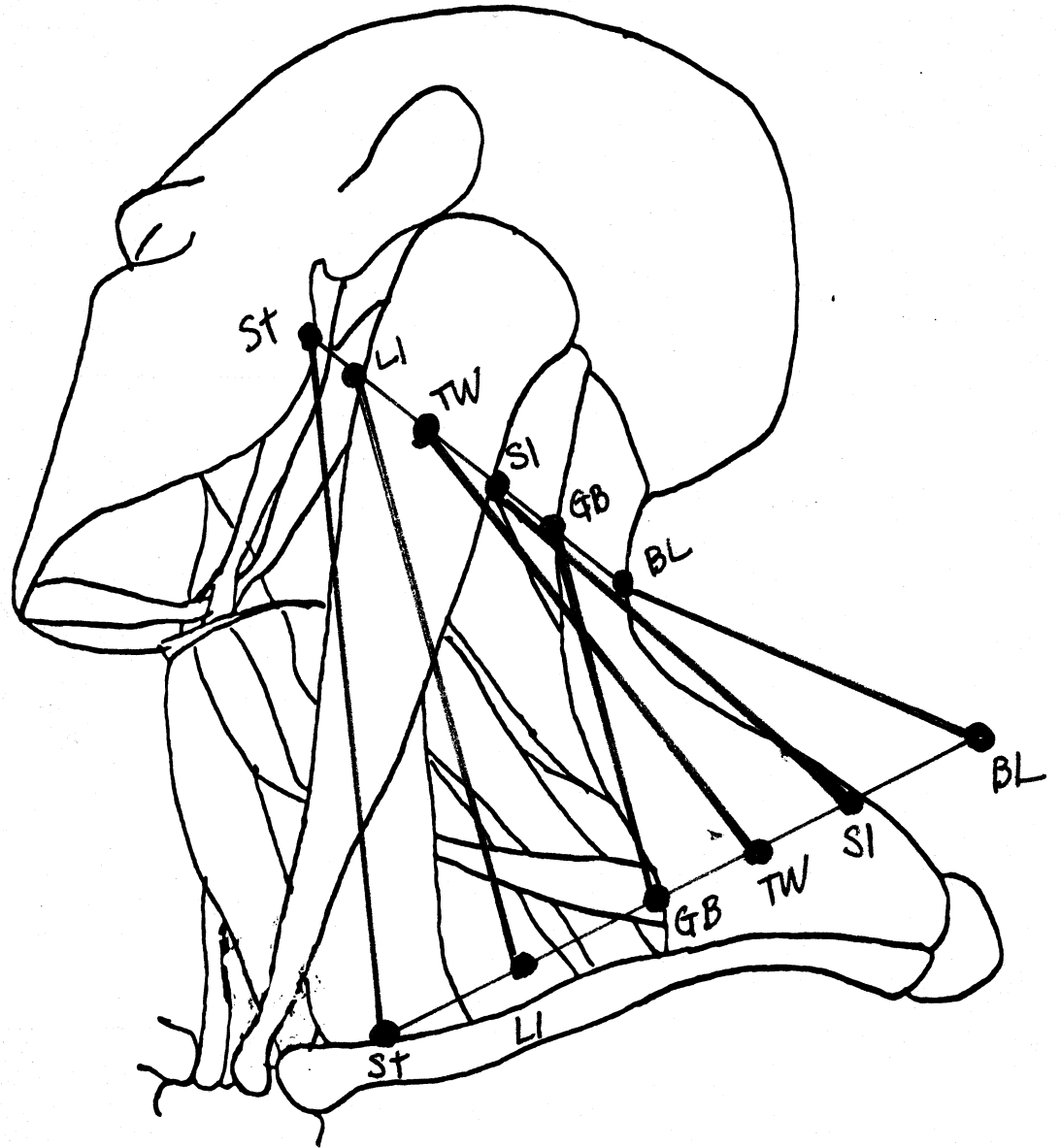

Kigai



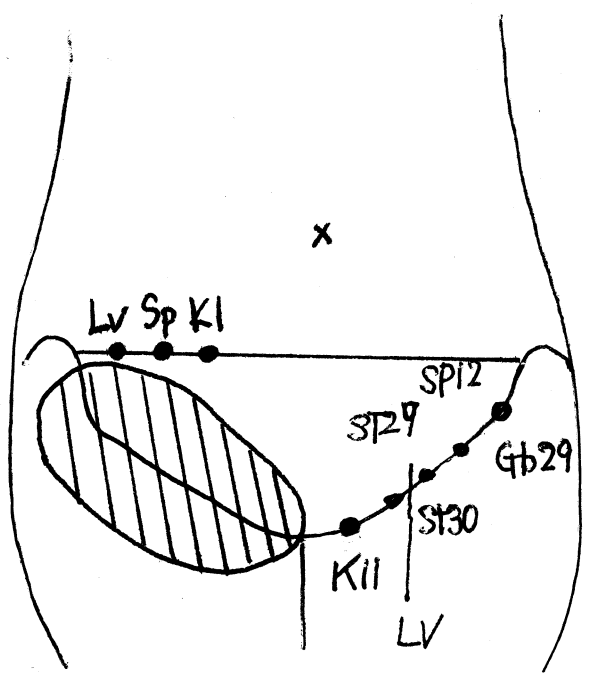

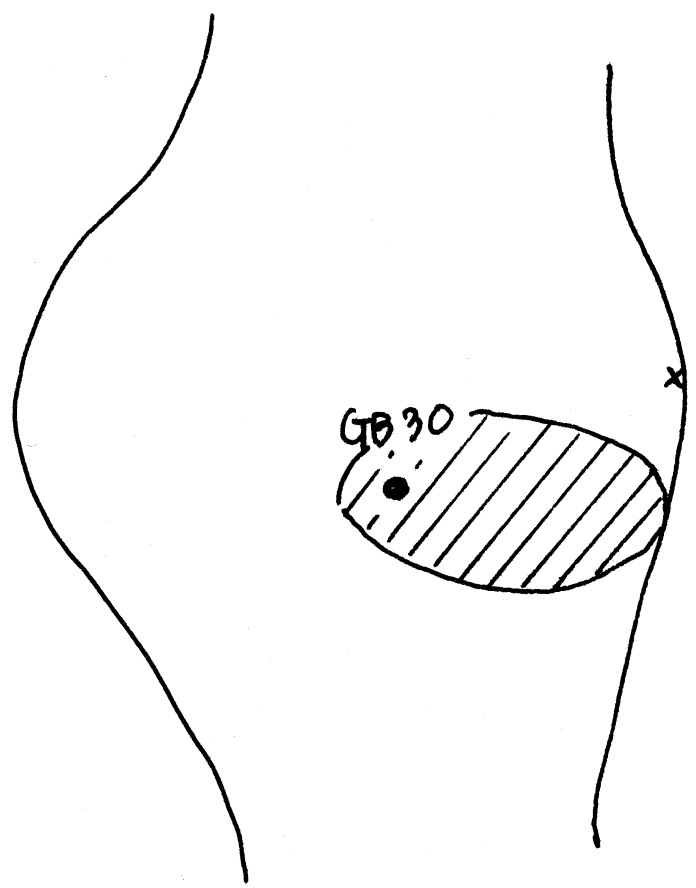

Ketsubon

